# GUS 2022 PATHOLOGY LAB - I

Dr. Nisreen Abu Shahin
Associate professor of Pathology
Faculty of Medicine

#### **HYDRONEPHROSIS**

- Causes ? Congenital and acquired
- •Consequences?
  Chronic renal failure if not treated early

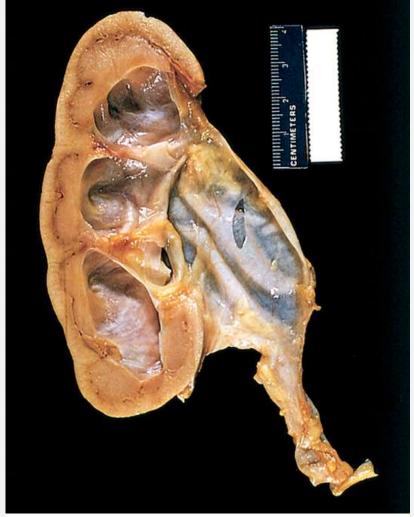

© Elsevier. Kumar et al: Robbins Basic Pathology 8e - www.studentconsult.com

# SIMPLE RENAL CYSTS

what is the clinical significance?

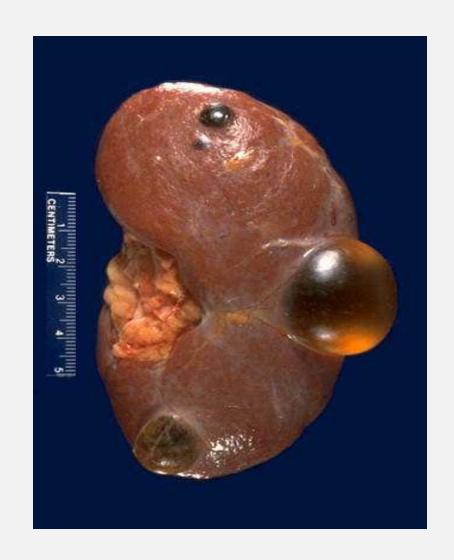

## PKD ADULT TYPE

- •what is the clinical significance?
- name genetic abnormalities.

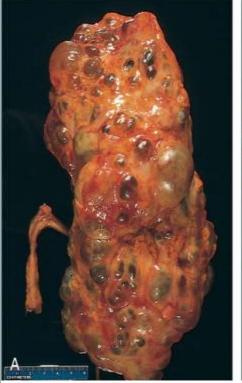

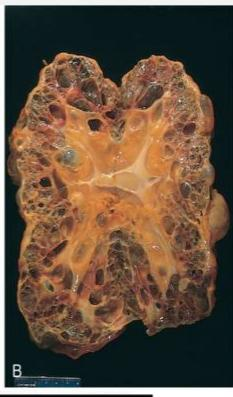

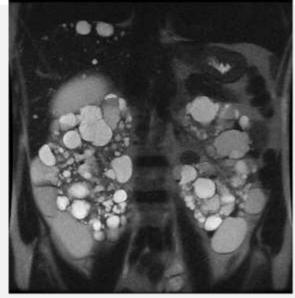

#### NEPHRONOPHTHISIS-MEDULLARY CYSTIC DISEASE COMPLEX

- Location of cysts?
- what is the clinical significance?

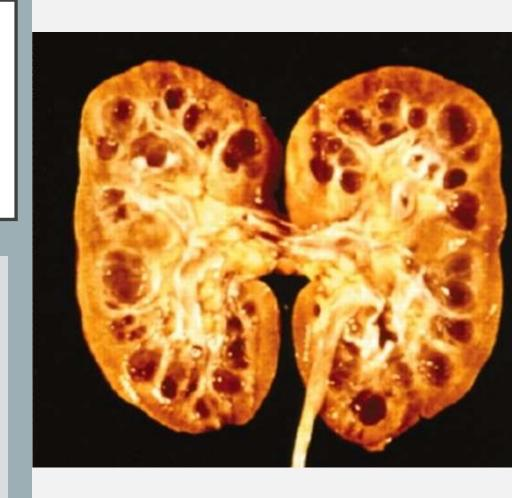

## CLEAR RENAL CELL CARCINOMA

•Name a genetic predisposing factor?

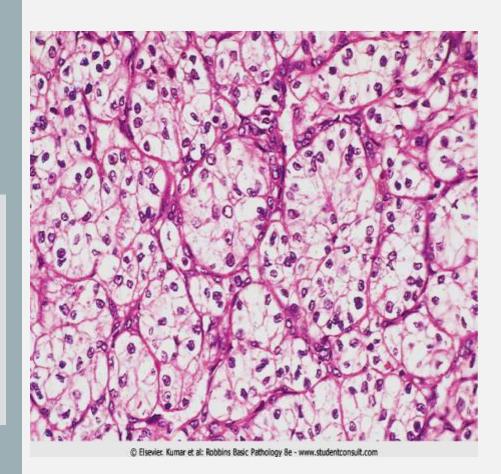

### RCC

- •Types?
- •morphology?
- paraneoplastic syndrome associated with this tumor?

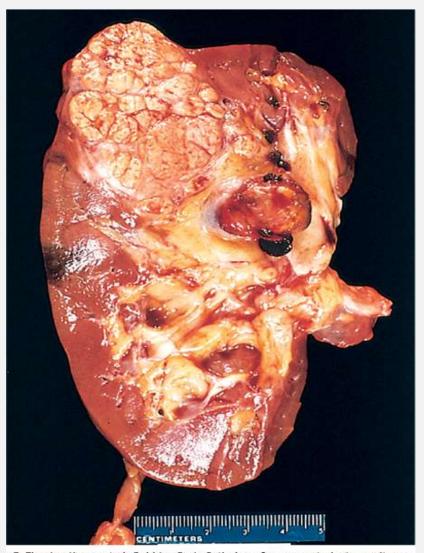

© Elsevier. Kumar et al: Robbins Basic Pathology 8e - www.studentconsult.com

# UROTHELIAL PAPILLARY CARCINOMA- LOW GRADE

Risk factors?

